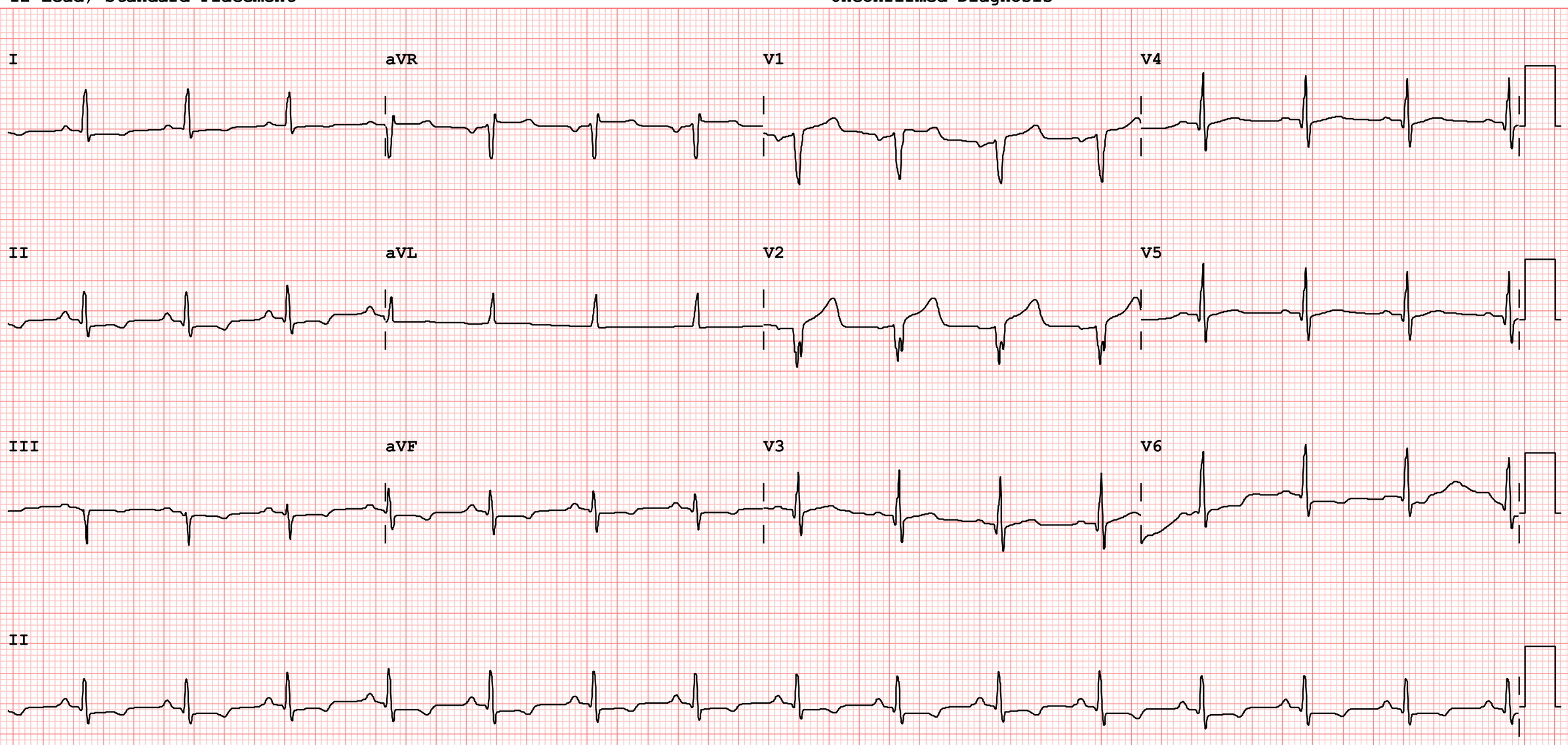
GOPIREDDY YUGANDHAR 09/08/2022 12:28:32

57 Years Male SRINIVASA HEART CENTRE,HNK,WGL.

Rate	89	. SINUS RHYTHM.....normal P axis, V-rate 50- 99
RR	674	. PROBABLE ANTEROSEPTAL INFARCT, OLD.....Q >30mS & abn ST-T, V1-V2
PR	150	. BORDERLINE REPOLARIZATION ABNORMALITY.....ST dep & abnormal T
QRSD	87	. BASELINE WANDER IN LEAD(S) V6
QT	350	
QTcB	426	
QTcF	399	
--AXIS--		
P	64	
QRS	-8	
T	241	

- ABNORMAL ECG -

12 Lead; Standard Placement Unconfirmed Diagnosis



Device: Speed: 25 mm/sec Limb: 10 mm/mV Chest: 10.0 mm/mV F 60~ 0.15-150 Hz 100B CL P?